



Orthodontic Case with Asteria

DR. VALERIA REZZOLA
Private dental practice in Catania - Italy

CLINICAL CASE

The patient came to our office with a large diastema between 31 and 41. It was decided to solve this by distributing orthodontically the space between the four incisors and later carry out composite reconstructions. In this way we avoided to create two large central teeth which would have been aesthetically unpleasant.



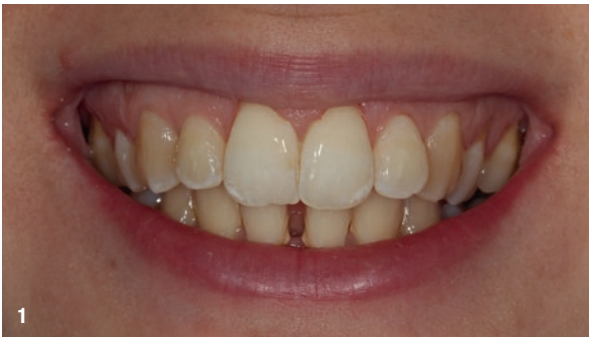

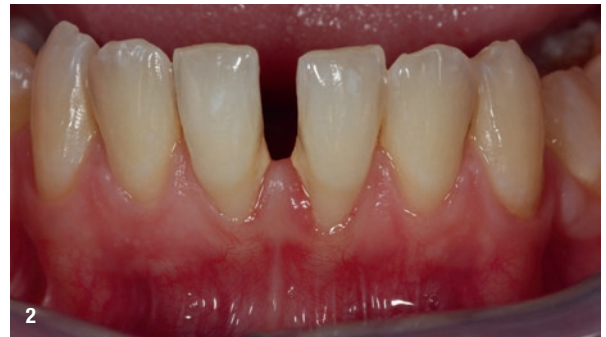

1-2 Intraoral picture showing the lower diastema



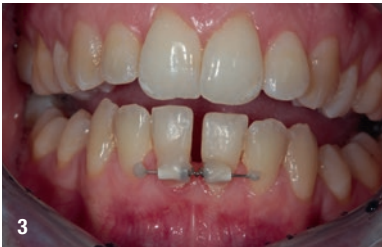

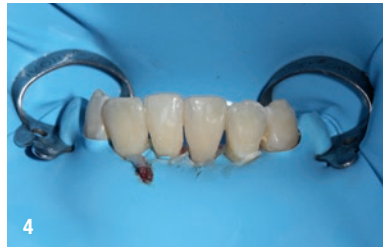

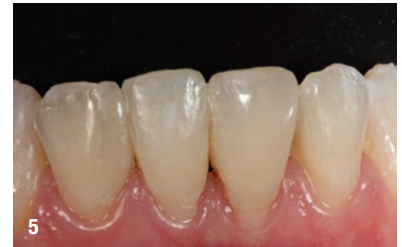

Orthodontic treatment for the partial closing of the diastema

At the end of the orthodontic treatment the procedure was completed with 4 reconstructions on the mesial side of the 4 lower incisors with the masses Body and Enamel of the composite Estelite Asteria

Final image after the dam removal



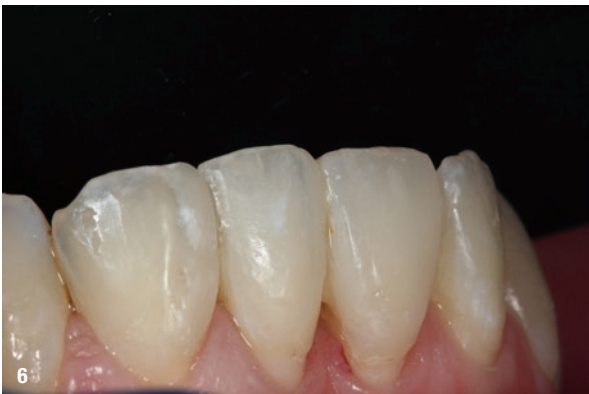

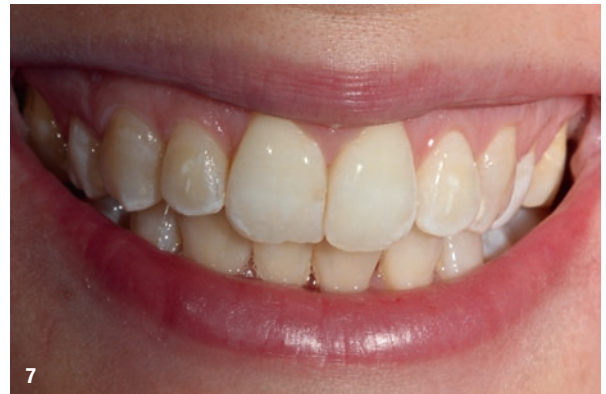

Detail of the row

Overview after the rubber dam removal